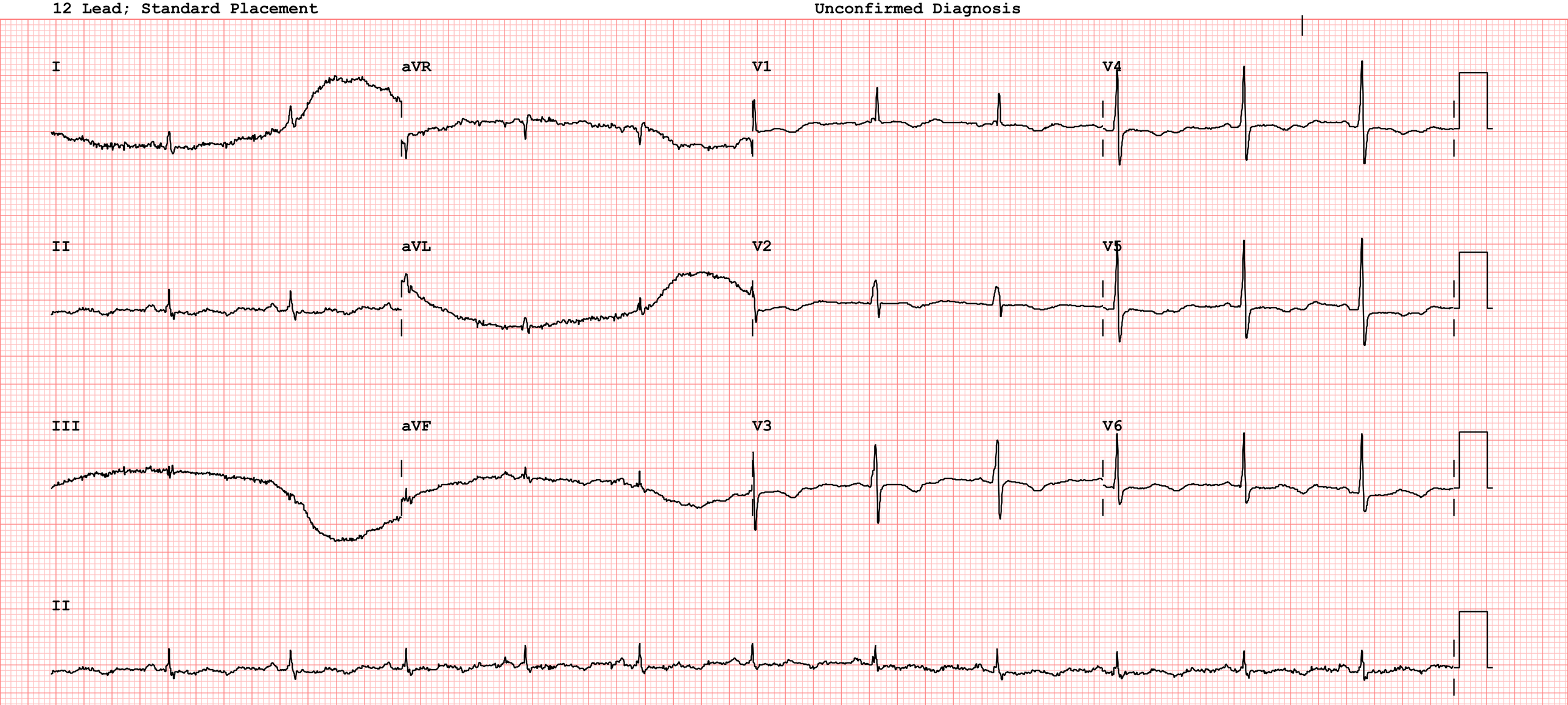
MALA SULOCHANA 26/09/2020 15:43:11

50 Years Female SRINIVASA HEART CENTRE,HNK,WGL.

Rate	70	. SINUS RHYTHM	normal P axis, V-rate 50- 99
RR	857	. LOW VOLTAGE, EXTREMITY LEADS	all extremity leads <0.5mV
PR	143	. CONSIDER RIGHT VENTRICULAR HYPERTROPHY	large R or R' V1/V2
QRSD	100	. NONSPECIFIC T ABNRM, ANTEROLATERAL LEADS	T <-0.10mV, I aVL V2-V6
QT	547	. PROLONGED QT INTERVAL	QTc >510mS
QTcB	591		
QTcF	576		
--AXIS--			
P	63		
QRS	57		
T	243		

- ABNORMAL ECG -

12 Lead; Standard Placement Unconfirmed Diagnosis



Device: Speed: 25 mm/sec Limb: 10 mm/mV Chest: 10.0 mm/mV F 60~ 0.15-150 Hz 100B CL P?